

PAPER

Evaluation of facial expression in acute pain in cats

E. HOLDEN*, G. CALVO*, M. COLLINS*, A. BELL*, J. REID*, E. M. SCOTT† AND A. M. NOLAN‡

*School of Veterinary Medicine, University of Glasgow, Glasgow G61 1QH †School of Mathematics and Statistics, University of Glasgow, Glasgow G12 8QW ‡School of Life, Sports and Social Sciences, Edinburgh Napier University, Edinburgh EH11 4BN

OBJECTIVES: To describe the development of a facial expression tool differentiating pain-free cats from those in acute pain.

METHODS: Observers shown facial images from painful and pain-free cats were asked to identify if they were in pain or not. From facial images, anatomical landmarks were identified and distances between these were mapped. Selected distances underwent statistical analysis to identify features discriminating pain-free and painful cats. Additionally, thumbnail photographs were reviewed by two experts to identify discriminating facial features between the groups.

RESULTS: Observers (n=68) had difficulty in identifying pain-free from painful cats, with only 13% of observers being able to discriminate more than 80% of painful cats. Analysis of 78 facial landmarks and 80 distances identified six significant factors differentiating pain-free and painful faces including ear position and areas around the mouth/muzzle. Standardised mouth and ear distances when combined showed excellent discrimination properties, correctly differentiating pain-free and painful cats in 98% of cases. Expert review supported these findings and a cartoon-type picture scale was developed from thumbnail images.

CLINICAL SIGNIFICANCE: Initial investigation into facial features of painful and pain-free cats suggests potentially good discrimination properties of facial images. Further testing is required for development of a clinical tool.

Journal of Small Animal Practice (2014) **55**, 615–621 DOI: 10.1111/jsap.12283

Accepted: 15 September 2014; Published online: 30 October 2014

INTRODUCTION

The inability of animals to self-report their symptoms provides a major challenge for observers attempting to assess pain. The medical profession faces a similar challenge in the case of nonverbal humans, for instance infants and adults with cognitive impairment. Consequently, in both humans and more recently in veterinary medicine, observer-based pain assessment tools have been developed that use a range of cues or behaviours for assessing pain. These may include body movements and posture, physiological variables and in the case of human neonatal and paediatric patients, crying and facial expression (Stevens *et al.* 1996, Bussières *et al.* 2008, Brondani *et al.* 2013). Of these, facial expression is considered a sensitive indicator of noxious procedures, and extensive research has centred on the use of facial expression for measuring acute and postoperative pain intensity in neonates (Grunau *et al.* 1998, Tomlinson *et al.* 2010). Facial expression scales may also be incorporated into multidimensional measure pain instruments that combine behavioural and physiological parameters (Stevens *et al.* 1996, Hand *et al.* 2010).

Darwin (1872) proposed that non-human animals demonstrate facial expression when he stated animals were capable of expressing emotion, including pain, through facial expression. Recently, a growing interest in facial expression has developed as a possible means of assessing pain in non-human animals. The mouse grimace scale (MGS) (Langford *et al.* 2010) is a standardised facial coding system developed by observing changes in facial expression after a noxious stimulus. Similarly, the rat grimace scale (RGS) was developed (Sotocinal et al. 2011) and both scales demonstrated high accuracy, reliability and validity. Further studies have involved rabbits (RbGS) (Keating et al. 2012) and more recently the development of a pain expression scale for horses has been described (Dalla Costa et al. 2014).

The recognition of pain in cats is difficult and has been suggested as one cause of the sub-optimal treatment of pain in this species (Lascelles et al. 1999). The purpose of this study was to identify anatomical landmarks and measurable distances on two-dimensional (2D) digital facial images of the feline face, which would discriminate between pain-free and acutely painful cats and to further investigate whether observers could use visual cues based on these findings to distinguish between pain-free and acutely painful cats. The intention was to use the results to construct a caricature faces scale, ultimately to complement the described composite measure pain scale for cats (CMPS-feline) for the assessment of acute pain in cats (Calvo et al. 2014).

MATERIALS AND METHODS

Study 1: Facial landmark development

Fifty-nine 2D facial images of healthy, pain-free cats were collected from a variety of sources such as veterinary clinics, cat breeders and cat owners recruited from the general public. Each image was a clear, un-obscured, front-on portrait that included the tips of the ears. Photo images were to be of good quality, focused on the face and taken directly in front for a symmetrical view. Firm restraint was avoided. Photos were recommended not be taken in bright light, spotlights or with flash in order to prevent light shadows and squinting due to bright light. All images were formatted using Fiji, an open source computer software package (Schindelin et al. 2012). Each image was aligned to avoid rotation, portraying a true portrait format, cropped to include only the face and standardised to a set pixel width size of 1000. After landmarking, each image was saved to file (Fig 1a, b).

Seventy-eight landmarks (points) were chosen on the feline face based on anatomical knowledge and ease of identification on 2D images and between cats with different hair lengths (Appendix 1). Preliminary landmarks were numerically identified on each 2D facial image using the software package Fiji (Schindelin et al. 2012).

Following identification of landmarks, 80 distances between pairs of landmarks were developed based on the accuracy of measurement and where changes might be expected between painful and pain-free cats incorporating knowledge of facial changes described during pain in other species. The 80 distances were measured and analysed.

Subsequently, a separate group of cats undergoing postoperative care or hospitalised for traumatic or medical conditions were recruited. Each cat was assessed by an attending veterinarian and allocated a pain score using a numerical rating scale (NRS) (0 for no pain and 10 for worst pain imaginable). For the purposes of this study, those cats awarded scores of 1 or greater were classified as painful. If analgesia was required, a 2D portrait facial image was obtained before analgesia administration. All cats recruited were scored for sedation using a simple descriptive scale (0 to 3) modified from Lascelles et al. (1994) (see Appendix 2). Cats with a sedation score of greater than 1 or those with facial disfigurement (e.g. enucleation, pinnal amputation) were excluded. Twenty-eight painful cat portrait images were obtained and each was landmarked with the anatomical points identified from the pain-free cats (controls).

Study 2: Observer discrimination of pain exercise

Sixteen feline facial images were presented in a PowerPoint presentation in no particular order to a group comprising veterinary surgeons, veterinary nurses, students and support staff (n=68). The photographs presented were from the two groups of images collected as outlined in study 1. Seven images were from the pain-free (control) group (NRS=0) and nine images were cats from the subsequent group of cats rated to be in pain (NRS=1 or greater) by the attending veterinarian using an NRS. Images were displayed for 10 seconds and each respondent marked on a score sheet whether they thought the cat was painful, yes or no, based

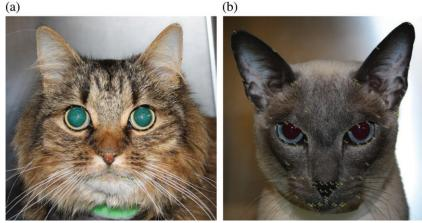

FIG 1. 2D facial images of cats used to develop faces descriptors. Thirty-six paired (right and left face) and six single anatomical landmarks were identified to allow for measurement between points. (a) Domestic shorthair with landmarks. (b) Pedigree with landmarks

(a)

on facial expression. Analysis included tabulation of percent correctly identified and a Pearson correlation analysis of the percent correct and NRS scores.

Study 3: Facial discrimination and development of facial pain assessment tool

Using the database of 87 landmarked facial images (59 pain-free and 28 painful faces) 80 distances identified underwent analysis to reduce the number of distances and assess whether particular distances could discriminate between painful and pain-free cats. To control for size variability between photographs, standardisation of the measured distances was performed against the distance between the outer bases of the ears for the final analyses. The choice of distance with which to standardise against was made on the basis of the consistency of measurement. The total number of distances was then reduced by principal components analysis and factor analysis. Linear discriminant analysis was then used to find the best linear combination of the factors to distinguish between painful and pain-free cats.

A second study was carried out to provide independent and confirmatory identification of painful and pain-free features. This exercise was conducted by displaying two groups of thumbnail images created from the database of facial images and presenting them to two of the authors (JR and AN) with specialist expertise in pain assessment. One image group contained the 28 painful cat facial images and the other contained 51 pain-free images. The experts were asked to look at the images and identify features of the feline face they believed discriminated between these two groups.

The distances identified by the discriminant analysis in conjunction with the two experts' identified features were used to form the basis of a feline "faces" categorical scale depicting an increasing level of pain.

RESULTS

Study 1: Facial landmark development

Cats from which the 59 pain-free images were obtained included 35 domestic shorthair, 10 domestic longhair and 14 purebred cats (six Siamese and eight Persians). Thirty-six paired (right and left faces) and six single anatomical landmarks were chosen as being easily identifiable to allow for consistent measurement between points. Of the paired landmarks, 10 were associated with the ear, 5 with the nose, 11 with the eyes, 4 with the lips, 5 with the muzzle and 1 with the forehead. The six single landmarks were associated with the forehead, nose and mouth (Fig 1a, b).

For painful cat faces, 28 cats (19 domestic shorthair, 2 domestic longhair and 7 purebred) were recruited from a number of clinical locations including two small animal general practices and three veterinary university teaching hospitals. All painful cats were recruited as part of a study to validate a CMPS-feline. The mean NRS score was 3 (range 1 to 9). Six of the 28 scores were postoperative pain scores for surgical conditions such as fracture repair, neutering and skin biopsy. Five of these cats had a sedation score of 0 and one had a sedation score of 1 at the time of scoring and facial imaging. The remaining 22 cats had sedation scores of 0 and were hospitalised for non-surgical conditions such as abdominal pain, pelvic fracture and acute renal failure. At recruitment, 11 cats had received analgesia (eight had received opioids and three had received meloxicam) and 14 cats had received no analgesia. In three cats it was unidentified whether they had received analgesia or not. Each of the paired and single anatomical landmarks identified in the pain-free cat images were plotted on each painful cat facial images.

Study 2: Observer discrimination of pain exercise

Observers comprised five veterinary nurses, one animal care assistant, five veterinary students, nine interns, 12 residents of varying disciplines, 10 senior university clinicians and 26 general practice veterinarians.

Of the 16 cat facial images shown to observers, 9 had been assessed as being in pain and seven were control cats. The percentage correctly identified ranged from 18 to 94%. (Table 1). In six cases (four control and two painful), less than 50% observers scored correctly.

Two individuals scored 15 of 16 cats correctly while six individuals scored eight or less cats correctly. Forty-six observers, of various experience levels, identified 10, 11 or 12 cats correctly. The percentage correctly identified showed only a weak correlation (Pearson correlation=0.214) with the NRS scores.

Study 3: Facial discrimination

Eighty distances (between pairs of landmarks) were initially identified. Principal component analysis identified six factors that explained more than 85% of the variation in the facial distances; thereafter a varimax factor analysis was carried out to identify these factors. The distance variables were first sorted and any variable with a loading less than 0.5 was set to 0. The six factors were then used as the explanatory variables in a linear discriminant analysis with cross-validation. Using all factors, the percent discrimination was 86%. Subsequently, each factor individually was used in the same procedure, with percent discrimination varying between 52 and 74%. The key descriptions of the factors related to eye and ear, mouth and nose.

Table 1. Percentage	of correc	t class	ificati	on of 1	L6 faci	al ima	ges sh	own te	o 68 ve	eterina	ry sur	geons	and ve	eterina	ry nur	ses
Cat number	1	2	3	4	5	6	7	8	9	10	11	12	13	14	15	16
Control/painful	С	Р	С	Р	Ρ	С	Р	Ρ	С	Р	С	С	С	Р	Р	Р
NRS	0	8	0	7	7	0	7	2	0	6	0	0	0	2	4	1
Scored correctly (%)	39.7	75	94	92	23	26	53	67	59	35	88	25	18	63	82	71

C Control cat, P Cat scored as in pain using a numerical rating scale where 0=no pain and 10=worst pain imaginable

Individual mouth distances on average were statistically significantly different (P<0.05) between pain-free and painful cats. The standardised mouth distances showed good discrimination, the percentage correctly classified between pain-free and painful cats was 81%. There were five ear distances identified, three showed statistically significant differences between control and painful cats and when standardised, the four standardised ear distances were all statistically significant (note that four standardised distances as the fifth was used as the standardisation). The standardised ear distances showed good discrimination between the pain-free and painful cats, the percentage correctly classified between pain-free and painful cats was 95%. The standardised mouth and ear distances when combined showed excellent



FIG 2. Portrait depicting identified distances significantly different between painful and pain-free cats

discrimination properties, the percentage correctly classified between pain-free and painful cats was 98%. Identified distances are shown in the portrait image of Fig 2. The distances associated with the eyes were removed owing to concerns regarding changes in eye shape and the potential effects of opioids and sedatives/ tranquillisers.

Additionally, the two experts who looked at the thumbnail images identified important distinguishing features to include the landmarks on the ear as well as their position with respect to the eyes as well as the landmarks around the mouth.

There was also concern expressed regarding eye position and changes in eye shape due to effects of drugs such as opioids.

Facial pain assessment tool development

As a result of the discriminatory properties of the distances and the pain experts' discussions, an artist was consulted for the development of the pictorial "faces" tool. As a result, a faces scale was designed using the ear position (the slope of the line joining the base of the ear and tip of the ear) and the nose/muzzle shape. Caricatures were developed and sequenced as a facial scoring scale (Fig 3). Two caricature panels were created, one depicting the ear position, the other depicting the nose/muzzle shape. Each panel contained three faces depicting increasing pain; score ranged from 0 to 2.

DISCUSSION

Facial expression is an important feature of pain in human paediatric and neonatal medicine (Grunau & Craig 1987, Tomlinson *et al.* 2010). In veterinary medicine, interest in facial expression as a means of assessing pain is increasing.

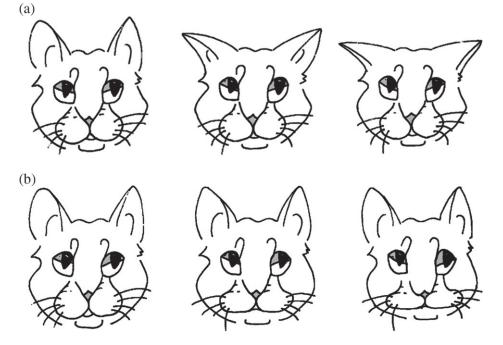

FIG 3. Cartoon images of faces highlighting changes that occur in two features (a) ears and (b) muzzle/cheek that occur in cats in acute pain compared with controls

The approach described here characterising facial features that discriminate cats in pain from pain-free cats differs from previously developed animal facial grimace scales such as those for the mouse, rat and rabbit (Langford *et al.* 2010, Sotocinal *et al.* 2011, Keating *et al.* 2012). These scales characterised facial features or action units that were observed for change using video footage after a pain stimulus. The approach adopted for this study was based on a mathematical basis for comparing movement of facial features between painful and pain-free cats. The method, similar to that used by Schiavenato *et al.* (2008), used distances between anatomical points to compare areas of possible facial expression in painful and pain-free cats. Given that facial expressions in cats have not been investigated previously, this method allowed analysis of a number of features in addition to those that might have been similar to other species.

Features that showed statistical difference between painful and pain-free cats included areas of the orbit (eyes), ears and mouth. These distinguishing features are similar to features reported to be significant in other facial scales such as the mouse and RGS (Langford *et al.* 2010, Sotocinal *et al.* 2011), which included orbital tightening, nose/cheek flattening, ear changes and whisker changes. Similar to other reports, the eyes were included as a distinguishing feature between painful and pain-free cats. However, the concern over the possible effects of analgesic drugs made interpretation of this finding difficult and this feature was ultimately omitted when the facial scale was developed. Further investigation into the effects of drugs such as analgesics and sedative drugs on facial changes is warranted.

Grimace scales for the mouse (Langford et al. 2010) and rat (Sotocinal et al. 2011) have been developed and coded in response to evoked non-clinical pain stimuli. Similarly a number of neonatal facial scales have been developed using evoked acute pain stimuli such as heel sticks and venepuncture (Grunau et al. 1990, Schiavenato & von Baeyer 2012). However postoperative and disease-associated pain that is longer lasting and arguably less acute in nature may result in less obvious pain expression over time. Accordingly, the validity of such scales for assessing postoperative pain in a clinical setting is unknown. In contrast, pain aetiologies in this study were variable in type and intensity due to the clinical nature of the population of cats recruited for the study. A painful face can be demonstrated across varying types of stimuli as shown in the MGS study (Langford et al. 2010). Despite the controlled nature of the noxious stimulus, Langford et al. (2010) demonstrated facial changes in response to a range of somatic and visceral assays varying in duration and intensities. Additionally, the Neonatal Facial Coding System (Grunau & Craig 1987) has also been shown to be useful for both acute procedures in infants and in the postoperative period after abdominal and thoracic surgeries (Peters et al. 2003). Therefore, given the aim of developing a tool for clinical use, the facial changes demonstrated have been characterised in response to clinical pain (postoperative and disease-associated), which will make it useful in a clinical setting.

The MGS, RGS and RbtGS (Langford *et al.* 2010, Sotocinal *et al.* 2011, Keating *et al.* 2012) used the same individual for the painful and pain-free images by observing images before and

after a painful stimulus, providing a baseline for the comparison of the painful face. However in the clinical study reported here, it proved impossible to obtain a pain-free image of individual cats in the pain group as cats recruited to the study presented for a painful condition. An alternative approach in a clinical situation would be to obtain facial images for comparison before and after analgesia administration on the assumption that analgesic administration would reduce pain intensity.

The recognition of pain using the facial images exercise demonstrated that some veterinary professionals could identify cats in pain from non-painful cats from the 2D images alone, but the majority had difficulty in doing so. Five of the 16 facial images where the majority of observers wrongly classified the pain status included two cats with high pain scores (NRS=7). This may be a reflection that cats generally display more subtle pain behaviours that extend to subtle changes in facial cues or it may be that those who deal with pain on a more regular basis may become desensitised to it (Balda *et al.* 2000). Given the possible subtlety of changes in the feline face due to pain, training may be required to direct the observer's attention to specific features as in the MGS study, where observers were provided with a short training session before use of the scale (Langford *et al.* 2010).

It is possible that body language and posture play an equally important role in providing information to the observer about pain status. The Colorado State University Feline Acute Pain Scale (Hellyer *et al.* 2006), though not a validated pain scale, includes illustrations of different body postures in cats experiencing different levels of pain. This provides a useful and visual example of cues to evaluate pain.

Limitations regarding the collection of facial images include lack of image control. Multiple people collected facial images and despite guidelines there was variation in the standard of the image. To account for this difficulty, photographs were standardised for comparison. The assessments of facial expression in other animal grimace scales (Langford et al. 2010, Sotocinal et al. 2011, Keating et al. 2012) have been based on still images grabbed from video footage. This avoids the need for a subjective judgement as to when is the optimum time to take a still photograph and allows the investigator to obtain a clear facial image at a point when facial expression in response to pain is at its most obvious. An added advantage of video is the ability to continuously record a patient from a distance, whereas the presence of a camera in close proximity to the face may influence the cat's behaviour and facial expression. However, this technique is more time consuming and equipment-reliant, something which would have been difficult in the multi-centre set-up in which the study was conducted.

In the clinical setting, a pain assessment tool that discriminates only between pain and no pain is of limited value compared with an evaluative instrument that provides information as to the level of intensity of the pain. Like the MGS (Langford *et al.* 2010) and RGS (Sotocinal *et al.* 2011), the feline facial scale described here is based on a 3-point intensity scale with three illustrations portraying increasing pain. Three facial expressions might be considered to be too few for a useful clinical evaluative tool, but in paediatric medicine, clinically useful tools include CRIES (Krechel & Bildner 1995) and premature infant pain profile (PIPP) (Stevens *et al.* 1995) where the facial expressions comprise a 3-point and 4-point intensity scale respectively. Notably, the facial component of both these scales does not stand alone, but is embedded within a multidimensional pain assessment instrument. This is consistent with the intention to combine the facial scale described here with the Glasgow CMPS-feline (Calvo *et al.* 2014) to create a single acute pain assessment tool. Further investigation with the cartoons include their usefulness for training the observer to recognise pain-face features in addition to testing the combined tool (CMPS-feline and faces).

This study is the first to demonstrate that facial features can be used to discriminate between painful and pain-free cats and subsequent development of the facial scale represents a potentially significant advance in the measurement of acute pain in cats. Further studies will investigate its validity, reliability and responsiveness.

Acknowledgements

We gratefully acknowledge Zoetis for their financial support of this study. In addition, we would like to thank Irene Espadas Santiuste and Lynne Hughes (University College Dublin), Ava Firth and colleagues (VetsNow Nottingham), Alex Dugdale and colleagues (Liverpool University) and Kelly Bole and Frances McLauchlan (Abbey Veterinary Group), the staff at Glasgow University Small Animal Veterinary Hospital and the owners of the cats included in this study.

Conflict of interest

None of the authors of this article has a financial or personal relationship with other people or organisations that could inappropriately influence or bias the content of the paper.

References

- Balda, R., Guinsburg, R., de Almeida, M. F. B., et al. (2000) The recognition of facial expression of pain in full-term newborns by parents and health professionals. Archives of Pediatrics and Adolescent Medicine 154, 1009-1016
- Brondani, J. T., Mama, K. R., Luna, S. P. L., et al. (2013) Validation of the English version of the UNESP-Botucatu multidimensional composite pain scale for assessing postoperative pain in cats. BMC Veterinary Research 9, 143

- Bussières, G., Jacques, C., Lainay, O., et al. (2008) Development of a composite orthopaedic pain scale in horses. *Research in Veterinary Science* 85, 294-306 Calvo, G., Holden, E., Reid, J., et al. (2014) Development of behaviour-based measurement tool with defined intervention level for assessing acute pain in cats.
- Journal of Small Animal Practice **55**, 622-629 Dalla Costa, E., Minero, M., Lebelt, D., et al. (2014) Development of the horse grimace scale (HGS) as a pain assessment tool in horses undergoing routine castration. *PLoS One* **9**, 1-10
- Darwin, C. R., (1872) The Expression of the Emotions in Man and Animals. 1st edn. John Murray, London, UK
- Grunau, R. V. & Craig, K. D. (1987) Pain expression in neonates: facial action and cry. Pain 28, 395-410
- Grunau, R. V., Johnston, C. C., Craig, K. D., et al. (1990) Neonatal facial and cry responses to invasive and non-invasive procedures. Pain 42, 295-305
- Grunau, R. E., Oberlander, T., Holsti, L., et al. (1998) Bedside application of the Neonatal Facial Coding System in pain assessment of premature neonates. *Pain* 76, 277-286
- Hand, I. L., Noble, L., Geiss, D., et al. (2010) COVERS neonatal pain scale: development and validation. International Journal of Pediatrics 2010, 496-719
- Hellyer, P. W., Uhrig, S. R. & Robertson, N. G. (2006) http://www.cvmbs.colostate. edu/ivapm/professionals/members/drug_protocols/. Accessed February 3, 2013
- Keating, S. C. J., Thomas, A. A., Flecknell, P. A., et al. (2012) Evaluation of EMLA cream for preventing pain during tattooing of rabbits: changes in physiological, behavioural and facial expression responses. PLoS One 7, e44437
- Krechel, S. W. & Bildner, J., (1995) CRIES: a new neonatal postoperative pain measurement score. Initial testing of validity and reliability. *Paediatric Anaesthesia* 5, 53-61
- Langford, D. J., Bailey, A. L., Chanda, M. L., et al. (2010) Coding of facial expressions of pain in the laboratory mouse. *Nature Methods* 7, 447-449
- Lascelles, B. D. X., Butterworth, S. J. & Waterman, A. E. (1994) Postoperative analgesic and sedative effects of carprofen and pethidine in dogs. *Veterinary Record* **134**, 187-191
- Lascelles, B. D. X., Capner, C. A. & Waterman-Pearson, A. E. (1999) Current British veterinary attitudes to perioperative analgesia for cats and small mammals. *Veterinary Record* 145, 601-604
- Peters, J. W. B., Koot, H. M., Grunau, R. E., et al. (2003) Neonatal facial coding system for assessing postoperative pain in infants: item reduction is valid and feasible. The Clinical Journal of Pain 19, 53-363
- Schiavenato, M., Byers, J.F., Scovanner, P. et al. (2008) Neonatal pain facial expression: evaluating the primal face of pain. Pain 138, 460-471
- Schiavenato, M. & von Baeyer, C. L. (2012) A quantitative examination of extreme facial pain expression in neonates: the primal face of pain across time. *Pain Research and Treatment* **2012**, 1-7
- Schindelin, J., Aranda-Carreras, I., Frise, E., et al. (2012) Fiji: an open-source platform for biological-image analysis. Nature Methods 9, 676-682
- Sotocinal, S. G., Sorge, R. E., Zaloum, A., et al. (2011) The rat grimace scale: a partially automated method for quantifying pain in the laboratory rat via facial expressions. *Molecular Pain* 7, 55-126
- Stevens, B. J., Johnston, C. C. & Grunau, R. V. (1995) Issues of assessment of pain and discomfort in neonates. *Journal of Obstetric, Gynecological & Neonatal Nursing* 24, 849-855
- Stevens, B. J., Johnston, C., Petryshen, P., et al. (1996) Premature infant pain profile: development and initial validation. The Clinical Journal of Pain 12, 13-22
- Tomlinson, D., von Baeyer, C. L., Stinson, J. N., et al. (2010) A systematic review of faces scales for the self-report of pain intensity in children. *Pediatrics* 126, 1168-1198

APPENDIX 1: CAT FACIAL LANDMARKS AND CORRESPONDING NUMBER – LEFT- AND RIGHT SIDE OF FACE

Pina/Auricular cardiageAnricular apar cranial degle142Anricular apar cranial degle142Dorsal origination of MCP243Dorsal origination of MCP344Dorsal origination of MCP445Caudal insertion of trags (incerial side)546Caudal insertion of trags (incerial side)748Caudal Antitragus (incerial side)849Antitragic border (incerial border)1051Tagle border (incerial border)1051Nasal Philtrum (on the planum nasale, above the philtrum12*52Caudal Antitrague (alge of external nanes1352Modal edge of external nanes145353Canali adge of planum nasale, above the philtrum1552Diffurm (on the planum nasale, above medial edge of nanes1855Canali edge of planum nasale obove medial edge of nanes1855Canali edge of planum nasale above instant edge1754Canali edge of planum nasale above instant edge of nanes2057Lateral apheptral commissure2158Canali edge of planum nasale above instant edge2259Medial origination edge2360Lateral apheptral commissure2360Lateral apheptral commissure2360Lateral apheptral commissure2453Lateral apheptral commissure2562Vertral eyelid2663Lateral	Anatomical landmark name	Landmark number – right-hand side	Landmark number – left side
Maginal cutaneous pouch (MCP)243Ventral tramination of MCP344Ventral tramination of MCP445Caudal insertion of tragus (lateral side)647Caudal insertion of tragus (lateral side)748Caudal Antitragus (lateral side)849Caudal Antitragus (lateral side)849Caudal Antitragus (lateral side)849Antitragic border (lateral border)950Tagic border (letalla border)1051Nose11*52Nasal Philtrum (on the planum nasale, above the philtrum12*52Antitragi deg of the planum nasale, above the philtrum1352Antitragi deg of external nares1453Abital dig of external nares1453Canali deg of planum nasale, above bateral edge of nares1855Canali deg of planum nasale above lateral edge of nares1855Canali edge of planum nasale above lateral edge of nares1856Canali edge of planum nasale above lateral edge of nares2057Eyes236060Uateral applehal commissure2057Ventral dorsel eyelid2863Lateral applehal commissure2863Lateral applehal commissure2865Canali eyelid2865Ventral eyelid2865Ventral eyelid3369Lateral eyelid of dorsal labal cdge3369Canali	Pinna/Auricular cartilage		
Maginal cutaneous pouch (MCP)243Ventral tramination of MCP344Ventral tramination of MCP445Caudal insertion of tragus (lateral side)647Caudal insertion of tragus (lateral side)748Caudal Antitragus (lateral side)849Caudal Antitragus (lateral side)849Caudal Antitragus (lateral side)849Antitragic border (lateral border)950Tagic border (letalla border)1051Nose11*52Nasal Philtrum (on the planum nasale, above the philtrum12*52Antitragi deg of the planum nasale, above the philtrum1352Antitragi deg of external nares1453Abital dig of external nares1453Canali deg of planum nasale, above bateral edge of nares1855Canali deg of planum nasale above lateral edge of nares1855Canali edge of planum nasale above lateral edge of nares1856Canali edge of planum nasale above lateral edge of nares2057Eyes236060Uateral applehal commissure2057Ventral dorsel eyelid2863Lateral applehal commissure2863Lateral applehal commissure2865Canali eyelid2865Ventral eyelid2865Ventral eyelid3369Lateral eyelid of dorsal labal cdge3369Canali	Auricular apex – cranial edge	1	42
Doradia origination of MCP344Caudal insertion of tragus (medial side)546Caudal insertion of tragus (medial side)647Caudal Antitragus (medial side)748Caudal Antitragus (medial side)849Caudal Antitragus (medial side)849Caudal Antitragus (medial side)849Caudal Antitragus (medial side)950Tragic Dorder (medial boder)950Tragic Dorder (medial boder)14*53Nose12*52Varial edge of the planum nasale, above the philtrum12*52Lateral edge of external nares1352Andial edge of external nares1453Labial philtrum1556Philtrum at the lip edge1754Cranali edge of planum nasale above medial edge of nares1855Cranal edge of planum nasale above lateral edge764Zyes595056Eyes2158Dorsal evella dorsal eyelid2360Lateral apieperal commissure2057Lateral apieperal commissure2966Cranali edge of fortal bone2865Cranal edge of ofortal bone2966Cranali edge of ofortal bone2966Cranal edge of ofortal bone3369Lateral apieperal commissure2966Cranal edge of ofortal bone3369Cranal edge of ofortal bone3			
Vertrain reaction of tragues (netrain side)445Caudal insertion of tragues (netrain side)647Caudal insertion of tragues (netrain side)748Caudal Antitragues (netrain side)849Caudal Antitragues (netrain side)849Caudal Antitragues (netrain side)849Antitragues (netrain side)950Tragle border (netrain border)950Nose1*52Nasal Philtrum (on the planum nasale, above the philtrum12*52Laterain edge of acternal nares1352Medial edge of external nares1453Philtrum at the lip edge165Canali edge of planum nasale above medial edge of nares1855Canali edge of planum nasale above medial edge of nares1855Canali edge of planum nasale above medial edge of nares1855Canali edge of planum nasale above medial edge of nares1856Canali edge of planum nasale above medial edge of nares2057Lateral applehral commissure2057Lateral applehral commissure2158Dorsal eyelid2250Lateral applehral commissure2360Lateral applehral commissure2461Lateral applehral commissure2865Canali vertial eyelid2662Keidial vertial eyelid3369Lateral applehral tone3369Frontal apped of of orsal labia do			
Caudal insertion of trague (metial side)546Caudal insertion of trague (metial side)647Caudal insertion of trague (metial side)849Caudal insertion of trague (metial side)950Tragic border (medial border)950Tragic border (medial border)950Nose12*12*Caudal and anses1452Canail edge of external nares1452Medial edge of external nares1453Labral edge of external nares1611*Canaile dege of external nares1611*Canaile dege of external nares1855Medial edge of external nares1956Philtrum at the lip edge1611*Canaile dege of planum nasale above medial edge of nares1855Canail edge of planum nasale above lateral edge of nares1956Eyes215858Dorsal eyelid236060Lateral abpheria commissure2158Dorsal eyelid256262Medial eyelid266262Lateral eyelid276464Lateral eyelid336969Lateral eyelid347051Lips11715455Canail edge of dorsal labia626262Medial eyelid28656262Lateral eyelid29666262<			
Caudal Insertion of trague (lateral side)647Caudal Antitrague (medial side)748Caudal Antitrague (lateral side)849Antitragie border (lateral lotder)950Tragle border (medial border)1051Nose11*52Nasal Philtrum (nt he planum nasale, above the philtrum12*52Antitragie determal nares1352Medial edge of external nares1453Labial philtrum552Philtrum at the lip edge1656Cranial edge of external nares1855Cranial edge of planum nasale above nedial edge of nares1855Cranial edge of planum nasale above nedial edge of nares1956Eyes55757Lateral dorsal eyelid205757Lateral dorsal eyelid236060Lateral dorsal eyelid246161Ventral eyelid256262Medial odrsal eyelid266363Lateral dorsal eyelid266364Ventral eyelid276424Zigomatic bone296666Cranial edge of dorsal lobial commissure2966Cranial eyelid336969Medial otral eyelid336969Medial otral eyelid336964Ventral eyelid31*764Lateral ventral eyelid35717			
Caudal Antitragus (medial side)748Caudal Antitragus (medial side)849Caudal Antitragus (medial side)950Tragic border (medial border)950Tragic border (medial border)151Nasal12*11Cranial edge of the planum nasale, above the philtrum12*1Lateral edge of external nares1352Medial edge of external nares1352Labial philtrum151Philtrum at the lip edge1616Orosolated in anasal cartilage (comma – lateral edge of nares1855Cranial edge of planum nasale above medial edge of nares1855Cranial edge of planum nasale above interal edge of nares2158Dorsolater in ansal cartilage (comma – lateral edge of nares2158Dorsal eyelid225959Medial aplapebral commissure236060Lateral adopt eyelid246158Dorsal eyelid24615856Cranial eyelid26636365Frontal process of frontal bone286565Frontal process of rontal bone317264Lateral dorsal eyelid326865Frontal process of rontal bone336965Frontal process of rontal bone336965Frontal process of rontal bone336965Frontal process of rontal bone35<	J T T		
Cauda Antiragio notice lateral solide)849Antiragio border (lateral solide)950Tragio border (medial border)1051Nose11*51Nosal Philtrum (on the planum nasale, above the philtrum12*Cranial edge of the planum nasale, above the philtrum1352Medial edge of external nares1453Labral edge of external nares1453Labral edge of external nares1611*Oranial edge of planum nasale above nedial edge of nares1855Cranial edge of planum nasale above lateral edge of nares1855Cranial edge of planum nasale above nedial edge of nares2057Cranial edge of planum nasale above nedial edge of nares2158Dorsal eyelid225959Medial palpebral commissure215855Orsal eyelid236060Lateral dorsal eyelid246124Ventral eyelid256262Medial ventral eyelid266363Lateral dorsal eyelid276424Agomatic process of frontal bone296565Cranial edge of dorsal labia326863Lateral eyelid357171Notal eyelid357171Ventral eyelid357171Ventral eyelid357171Ventral eyelid357171Ventral eyelid3			48
Antiragic border (ineral border)950Tragic border (medial border)1051Nose11**********************************		8	49
Nose 11* Nasel Philtrum (on the planum nasale, above the philtrum 12* Lateral edge of the planum nasale, above the philtrum 12* Lateral edge of external nares 13 52 Medial edge of external nares 13 52 Medial edge of external nares 13 52 Lateral page of external nares 16 0 Dorsolateral nasal cartilage (comma) – lateral edge 17 54 Cranial edge of planum nasale above medial edge of nares 18 55 Cranial edge of planum nasale above medial edge of nares 19 56 Eyes 12 58 Dorsal edge of planum nasale above lateral edge of nares 21 58 Dorsal edge of planum nasale above lateral edge of nares 23 60 Lateral pagebral commissure 21 58 Dorsal edgelid 22 59 Medial dorsal edgelid 26 63 Lateral ventral edgelid 26 63 Lateral ventral edge of dorsal bone 29 66 Cranial edge of dorsal labia 31 <td< td=""><td></td><td>9</td><td>50</td></td<>		9	50
Nasal Philtrum (on the planum nasale, above the philtrum11*Cranial edge of the planum nasale, above the philtrum1352Medial edge of external nares1453Labial philtrum1516Dorsoleteral nasal cartilage (comma) – lateral edge1652Cranial edge of planum nasale above neidle edge of nares1855Cranial edge of planum nasale above lateral edge of nares1956Cranial edge of planum nasale above lateral edge of nares2057Lateral palpebral commissure2158Dorsol eyelid2259Medial palpebral commissure2360Lateral edge of fontal bone2360Lateral edge of fontal bone2461Uentral eyelid2562Medial lorsal eyelid2663Lateral ventral eyelid2663Lateral ventral eyelid3067Lateral ventral eyelid3067Ligge of drosal labia3268Medial orsal orgonatic bone3067Ligge of drosal labia3268Median dorsal labia edge of ventral labia3369Ligge of ventral labia3470Median dorsal labia edge of ventral labia3470Median dorsal labia3672Nasal edge of ventral labia3672Nasal edge of ventral labia3672Nasal edge of ventral labia3672Nasal edge of ventral labia3672 </td <td>Tragic border (medial border)</td> <td>10</td> <td>51</td>	Tragic border (medial border)	10	51
Cranial edge of the planum nasale, above the philtrum12*Lateral edge of external nares1352Labial edge of external nares1453Labial philtrum155Dorsolateral nasal cartilage (comma) – lateral edge1754Cranial edge of planum nasale above medial edge of nares1855Cranial edge of planum nasale above medial edge of nares1956Éyes158Dorsolateral nasal cartilage (comma) – lateral edge of nares2057Lateral palpebral commissure2158Lateral palpebral commissure2158Dorsal eyelid2259Medial orsal eyelid2461Lateral aples leyelid2562Lateral ventral eyelid2663Lateral orsal eyelid2764Zygomatic process of frontal bone2966Cranial edge of orsal labia3170Hedial ventral eyelid3268Lips1171Shout/ Muzzle2663Lateral dorsal labia to philtrum31*14External edge of ventral labia3268Median orsal labial edge3369Stateral edge of ventral labia3470Median ventral labia3672Nasal edge of 'whisker pad"3672Nasal edge of 'whisker pad"3773Zygomatic code of 'whisker pad"3975Point between labial and zygomatic points39			
Cranial edge of the planum nasale, above the philtrum12*Lateral edge of external nares1352Labial edge of external nares1453Labial philtrum155Dorsolateral nasal cartilage (comma) – lateral edge1754Cranial edge of planum nasale above medial edge of nares1855Cranial edge of planum nasale above medial edge of nares1956Éyes158Dorsolateral nasal cartilage (comma) – lateral edge of nares2057Lateral palpebral commissure2158Lateral palpebral commissure2158Dorsal eyelid2259Medial orsal eyelid2461Lateral aples leyelid2562Lateral ventral eyelid2663Lateral orsal eyelid2764Zygomatic process of frontal bone2966Cranial edge of orsal labia3170Hedial ventral eyelid3268Lips1171Shout/ Muzzle2663Lateral dorsal labia to philtrum31*14External edge of ventral labia3268Median orsal labial edge3369Stateral edge of ventral labia3470Median ventral labia3672Nasal edge of 'whisker pad"3672Nasal edge of 'whisker pad"3773Zygomatic code of 'whisker pad"3975Point between labial and zygomatic points39	Nasal Philtrum (on the planum nasale)	11*	
Lateral edge of external names1352Medial edge of external names1453Labial philtrum15Philtrum at the lip edge16Dorsolateral nassal cartilage (comma) – lateral edge1754Cranial edge of planum nasale above medial edge of names1855Cranial edge of planum nasale above lateral edge of names1956Eyes2057Medial palpebral commissure2057Lateral palpebral commissure2158Dorsal eyelid2259Medial dorsal eyelid2360Lateral dorsal eyelid2663Lateral dorsal eyelid2663Lateral dorsal eyelid2663Lateral dorsal eyelid2764Youtral eyelid2865Cranial ventral eyelid3067Lizer lavental eyelid3170Hornal point of zygomatic bone3268Medial dorsal labia at philtrum31*5External edge of dorsal labia3268Medial dorsal labia edge3369External edge of ventral labia3470Median eventral labia3672Nasal edge of "whisker pad"3773Zygomatic edge of "whisker pad"3773Zygomatic edge of "whisker pad"3874Point between zygomatic points3975Point between zygomatic points3975Point between zygomatic points39<			
Media edge of external nares1453Labia philtrum1516Dorsolateral nasal cartlinge (comma) – lateral edge1754Cranial edge of planum nasale above medial edge of nares1956Cranial edge of planum nasale above medial edge of nares1956Eyes2057Lateral palpebral commissure2158Dorsal eyelid2360Lateral palpebral commissure2360Lateral palpebral commissure2461Unteral eyelid2562Medial dorsal eyelid2663Lateral palpebral commissure2663Lateral palpebral commissure2663Lateral dorsal eyelid2663Medial versal eyelid2663Lateral dorsal eyelid2966Cranial eyelid642966Cranial eyelid3369Lateral ventral eyelid3369Lateral ventral eyelid3369Cranial eyelid edge of ventral labia3470Medial ventral point of zygomatic bone3470Hordian ventral point of zygomatic bone3672Shout/Muzzle17373Shout/Muzzle215874Point between labial edge of "whisker pad"3672Nasal edge of "whisker pad"367273Shout/Muzzle387476Dirat edge of "whisker pad"3874P			52
Labia philtrum15Philtrum at the lip edge16Dorsolateral nasal cartilage (comma) – lateral edge1754Cranial edge of planum nasale above medial edge of nares1855Cranial edge of planum nasale above lateral edge of nares1956Eyes2057Medial palpebral commissure2057Lateral palpebral commissure2158Dorsal eyelid2259Medial dorsal eyelid2360Lateral dorsal eyelid2360Lateral dorsal eyelid2562Medial ventral eyelid2663Lateral ventral eyelid2663Lateral ventral eyelid2865Cranial rocess of rontal bone2865Frontal process of frontal bone2866Cranial ventral eyelid31*70Lateral edge of of orsal labia3269External edge of of orsal labia3269External edge of of orsal labia3369External edge of ventral labia3571Median orsal labial edge3369External edge of whisker pad"3672Nasal edge of "whisker pad"3672Nasal edge of "whisker pad"3874Point between labial and zygomatic points3975Point between labial and zygomatic points3975Point between labial and zygomatic points3975Point between labial and zygomatic points39 <td></td> <td></td> <td></td>			
Philtrum at the lip edge16Dorsolaterial nasal cartilage (comma) – lateral edge1754Cranial edge of planum nasale above medial edge of nares1956Cranial edge of planum nasale above medial edge of nares1956Eyes758Medial palpebral commissure2057Lateral palpebral commissure2158Dorsal eyelid2360Lateral aplebral commissure2461Lateral aplebral commissure2461Ustateral eyelid2663Lateral eyelid2663Lateral eyelid2663Lateral eyelid2764Yogomatic process of frontal bone2966Cranial ventral eyelid3067Lateral vogomatic bone2966Cranial edge of dorsal labia3268Median dorsal labial edge3369External edge of dorsal labia3268Median dorsal labial edge3369External edge of whisker pad"7071Median dorsal labial edge3369External edge of whisker pad"7373Anada edge of whisker pad"7474Point between labial and zygomatic points3975Point between labial and zygomatic points <td>-</td> <td></td> <td></td>	-		
Dorsolateral nasal cartilage (comma) - lateral edge1754Cranial edge of planum nasale above medial edge of nares1855Cranial edge of planum nasale above lateral edge of nares1956Eyes2057Lateral palpebral commissure2057Lateral palpebral commissure2158Dorsal eyelid2259Medial dorsal eyelid2360Lateral opale eyelid2461Ventral eyelid2562Medial ventral eyelid2663Lateral dorsal eyelid2764Zygomatic process of frontal bone2865Frontal process of strontal bone2966Cranial edge of dorsal labia3268Median dorsal labia3268Median dorsal labia3268Median obres3369External edge of dorsal labia3571Snout/Muzzie3571Labial edge of "whisker pad"3773Nasal edge of "whisker pad"3672Nasal edge of "whisker pad"3975Point between labial and zygomatic points3975Point between labial and zygomatic points3975Point between zygomatic and nasal edge4177			
Cranial edge of planum nasale above medial edge of nares1855Cranial edge of planum nasale above lateral edge of nares1956Eyes57Lateral palpebral commissure2057Lateral palpebral commissure2158Dorsal eyelid2259Medial dorsal eyelid2360Lateral dorsal eyelid2461Ventral eyelid2562Medial dorsal eyelid2663Lateral ventral eyelid2764Zygomatic process of frontal bone2865Frontal process of frontal bone2966Cranial ventral eyelid31*14Lips2562Upstantic process of gromatic bone3369Cranial ventral labia at philtrum31*14External edge of orsal labia3268Median dorsal labia edge3369External edge of winksker pad"3672Nasal edge of "whisker pad"3773Nasal edge of "whisker pad"3672Nasal edge of "whisker pad"3773Point between labial and zygomatic points3975Point between labial and zygomatic points3975Point between zygomatic and nasal edge4076Kenteral3874Point between zygomatic and nasal edge4171			54
Cranial edge of planum nasale above lateral edge of nares1956EyesMedial palpebral commissure2057Lateral palpebral commissure2158Dorsal eyelid2259Medial dorsal eyelid2360Lateral palpebral commissure2461Ventral eyelid2562Medial ventral eyelid2663Lateral dorsal eyelid2764Zygomatic nocess of fontal bone2865Frontal process of fontal bone2966Cranial ventral eyelid3067LipsVentral eyelid3268Ventral eyelid bone3067LipsVentral eyelid3268Median dorsal labia et philtrum31*70External edge of orsal labia3268Median ventral labia at philtrum31*70Shout/MuzzleVentral labia70Nasal edge of "whisker pad"3672Nasal edge of "whisker pad"3773Zygomatic edge of "whisker pad"3773Zygomatic edge of "whisker pad"3773Zygomatic edge of "whisker pad"3773Zygomatic edge of whisker pad"3773Zygomatic edge of "whisker pad"3874Point between labial and zygomatic points3975Point between labial and zygomatic points3975Point between labial and zygomatic points3874Point b			55
Eyes 20 57 Lateral palpebral commissure 21 58 Dorsal eyelid 22 59 Medial dorsal eyelid 23 60 Lateral dorsal eyelid 24 61 Ventral eyelid 25 62 Medial ventral eyelid 26 63 Lateral ventral eyelid 26 63 Lateral ventral eyelid 27 64 Zygomatic process of frontal bone 29 66 Frontal process of frontal bone 29 66 Cranial ventral eyelid at philtrum 31* 20 Ventral labia at philtrum 31* 20 External edge of dorsal labia 32 68 Median dorsal labia edge 33 69 External edge of ventral labia 35 71 Snout/Muzzle 21 36 72 Labial edge of "whisker pad" 36 72 Nasal edge of "whisker pad" 36 74 Point between labial and zygomatic points 39 75		19	56
Medial palpebral commissure 20 57 Lateral palpebral commissure 21 58 Dorsal eyelid 22 59 Medial dorsal eyelid 23 60 Lateral dorsal eyelid 24 61 Ventral eyelid 26 63 Medial ventral eyelid 26 63 Lateral ventral eyelid 26 63 Lateral ventral eyelid 27 64 Zygomatic process of frontal bone 28 65 Frontal process of zygomatic bone 29 66 Cranial ventral point of zygomatic bone 30 67 Lips Ventral labia at philtrum 31* Ventral labia at philtrum 31 69 External edge of ventral labia 34 70 Median onsel labia edge 33 69 External edge of "whisker pad" 77 73 Median ontral labia 34 70 Median ontral labia 37 73 <td></td> <td></td> <td></td>			
Lateral papebral commissure 21 58 Dorsal eyelid 22 59 Medial dorsal eyelid 23 60 Lateral dorsal eyelid 24 61 Ventral eyelid 25 62 Medial ventral eyelid 26 63 Lateral ventral eyelid 27 64 Zygomatic process of frontal bone 28 65 Frontal process of zygomatic bone 29 66 Cranial ventral point of zygomatic bone 30 67 <i>Lips</i> Ventral labia at philtrum 31* Sa Ventral labia at philtrum 31 * Sa 68 Median dorsal labia 32 68 Sa Median dorsal labia 34 70 Sa Median ventral labia 34 70 Sa Median ventral labia 35 71 Sa Median ventral labia 36 72 Sa Median dorsal labia 37 73 Zygomatic edge of "whisker pad" Sa 74		20	FZ
Dorsal eyelid2259Medial dorsal eyelid2360Lateral dorsal eyelid2461Ventral eyelid2562Medial ventral eyelid2663Lateral ventral eyelid2764Zygomatic process of frontal bone2865Frontal process of sygomatic bone2966Cranial ventral eyelid of zygomatic bone3067LipsExternal edge of dorsal labia31*Ventral lege of orsal labia3268Median dorsal labial edge3369External edge of ventral labia3470Median ventral labia3470Snout/Muzzle2123Labial edge of "whisker pad"3672Nasal edge of "whisker pad"3874Point between labial and zygomatic points3975Point between labial and zygomatic points3975Point between zygomatic and nasal edge4177			
Medial orsal eyelid 23 60 Lateral dorsal eyelid 24 61 Ventral eyelid 25 62 Medial ventral eyelid 26 63 Lateral ventral eyelid 27 64 Zygomatic process of frontal bone 28 65 Frontal process of zygomatic bone 29 66 Cranial ventral eyelid tone 30 67 Lips Ventral labia at philtrum 31* External edge of dorsal labia 32 68 Median dorsal labia edge 33 69 External edge of ventral labia 34 70 Median ventral labia 34 70 Snout/Muzzle 35 71 Labial edge of "whisker pad" 36 72 Nasal edge of "whisker pad" 39 75 Point between labial and zygomatic points 39 75 Point between zygomatic and nasal edge 40 76 Forehead 40 76			
Lateral dorsal eyelid 24 61 Ventral eyelid 25 62 Medial ventral eyelid 26 63 Lateral ventral eyelid 27 64 Zygomatic process of frontal bone 28 65 Frontal process of zygomatic bone 29 66 Cranial ventral opint of zygomatic bone 30 67 <i>Lips</i> Ventral labia at philtrum 31* External edge of dorsal labia 32 68 Median dorsal labial edge 33 69 External edge of ventral labia 34 70 Median ventral labia 37 73 Snout/Muzzle 37 73 Labial edge of "whisker pad" 38 74 Point between labial and zygomatic points 39 75 Point between labial and zygomatic points 40 76<			
Ventral eyelid2562Medial ventral eyelid2663Lateral ventral eyelid2764Zygomatic process of frontal bone2865Frontal process of zygomatic bone2966Cranial ventral point of zygomatic bone3067Lips131*1Ventral labia at philtrum31*68Median dorsal labial edge3369External edge of dorsal labia3470Median ventral labia3470Median ventral labia3571Snout/Muzzle3672Labial edge of "whisker pad"3672Nasal edge of "whisker pad"3874Point between labial at gyomatic points3975Point between zygomatic and nasal edge4076Forehead4177			
Medial ventral eyelid2663Lateral ventral eyelid2764Zygomatic process of frontal bone2865Frontal process of zygomatic bone2966Cranial ventral point of zygomatic bone3067Lips11*11*Ventral labia at philtrum31*68Median dorsal labial edge3369External edge of dorsal labia3268Median ventral labia3470Median ventral labia3571Snout/Muzzle3672Labial edge of "whisker pad"3672Nasal edge of "whisker pad"3874Point between labial and zygomatic points3975Point between zygomatic and nasal edge4076Forehead4177			
Lateral ventral eyelid2764Zygomatic process of frontal bone2865Frontal process of zygomatic bone2966Cranial ventral point of zygomatic bone3067Lips31*5Ventral labia at philtrum31*68Ketarnal edge of dorsal labia3268Median dorsal labia ledge3369External edge of ventral labia3470Median ventral labia3571Snout/Muzzle172Labial edge of "whisker pad"3672Nasal edge of "whisker pad"3773Zygomatic edge of "whisker pad"3975Point between labial and argomatic points3975Point between zygomatic and nasal edge4076Forehead4177			
Zygomatic process of frontal bone2865Frontal process of zygomatic bone2966Cranial ventral point of zygomatic bone3067Lips31*			
Frontal process of zygomatic bone2966Cranial ventral point of zygomatic bone3067Lips31*Ventral labia at philtrum31*68External edge of dorsal labia3268Median dorsal labial edge3369External edge of ventral labia3470Median ventral labia3571Snout/Muzzle11Labial edge of "whisker pad"3672Nasal edge of "whisker pad"3773Zygomatic edge of "whisker pad"3874Point between labial and zygomatic points3975Point between zygomatic and nasal edge4076Forehead4177			
Cranial ventral point of zygomatic bone3067Lips31*External edge of dorsal labia3268Median dorsal labial edge3369External edge of ventral labia3470Median ventral labia3470Median ventral labia3571Snout/Muzzle3672Labial edge of "whisker pad"3672Nasal edge of "whisker pad"3773Zygomatic edge of "whisker pad"3874Point between labial and zygomatic points3975Point between zygomatic and nasal edge4076Forehead4177			
LipsVentral labia at philtrum31*External edge of dorsal labia3268Median dorsal labial edge3369External edge of ventral labia3470Median ventral labia3471Snout/Muzzle11Labial edge of "whisker pad"3672Nasal edge of "whisker pad"3773Zygomatic edge of "whisker pad"3874Point between labial and zygomatic points3975Point between zygomatic and nasal edge4076Forehead171			
Ventral labia at philtrum31*External edge of dorsal labia3268Median dorsal labial edge3369External edge of ventral labia3470Median ventral labia3571Snout/Muzzle3672Labial edge of "whisker pad"3672Nasal edge of "whisker pad"3773Zygomatic edge of "whisker pad"3874Point between labial and zygomatic points3975Point between zygomatic and nasal edge4076Forehead4177			
External edge of dorsal labia3268Median dorsal labial edge3369External edge of ventral labia3470Median ventral labia3571Snout/Muzzle3672Labial edge of "whisker pad"3672Nasal edge of "whisker pad"3773Zygomatic edge of "whisker pad"3874Point between labial and zygomatic points3975Point between zygomatic and nasal edge4076Forehead7171		24 *	
Median dorsal labial edge3369External edge of ventral labia3470Median ventral labia3571Snout/Muzzle3672Labial edge of "whisker pad"3672Nasal edge of "whisker pad"3773Zygomatic edge of "whisker pad"3874Point between labial and zygomatic points3975Point between zygomatic and nasal edge4076Forehead7171			68
External edge of ventral labia3470Median ventral labia3571Snout/Muzzle3672Labial edge of "whisker pad"3672Nasal edge of "whisker pad"3773Zygomatic edge of "whisker pad"3874Point between labial and zygomatic points3975Point between zygomatic and nasal edge4076Forehead7471			
Median ventral labia3571Snout/Muzzle3672Labial edge of "whisker pad"3672Nasal edge of "whisker pad"3773Zygomatic edge of "whisker pad"3874Point between labial and zygomatic points3975Point between zygomatic and nasal edge4076ForeheadWhiskers/fibrissa above eye4177			
Snout/MuzzleLabial edge of "whisker pad"3672Nasal edge of "whisker pad"3773Zygomatic edge of "whisker pad"3874Point between labial and zygomatic points3975Point between zygomatic and nasal edge4076ForeheadWhiskers/fibrissa above eye4177	-		
Labial edge of "whisker pad"3672Labial edge of "whisker pad"3773Nasal edge of "whisker pad"3773Zygomatic edge of "whisker pad"3874Point between labial and zygomatic points3975Point between zygomatic and nasal edge4076ForeheadWhiskers/fibrissa above eye4177		30	71
Nasal edge of "whisker pad"3773Zygomatic edge of "whisker pad"3874Point between labial and zygomatic points3975Point between zygomatic and nasal edge4076ForeheadWhiskers/fibrissa above eye4177	,		
Zygomatic edge of "whisker pad"3874Point between labial and zygomatic points3975Point between zygomatic and nasal edge4076ForeheadWhiskers/fibrissa above eye4177			
Point between labial and zygomatic points3975Point between zygomatic and nasal edge4076Forehead7676Whiskers/fibrissa above eye4177	. .		
Point between zygomatic and nasal edge4076Forehead7076Whiskers/fibrissa above eye4177			
Forehead Whiskers/fibrissa above eye 41			
Whiskers/fibrissa above eye4177		40	76
	Forehead		
Forehead 78*	Whiskers/fibrissa above eye	41	77
	Forehead		78*

APPENDIX 2: SEDATION SCALE, MODIFIED FROM LASCELLES ET AL. (1994)

0: fully alert and able to stand and walk

1: alert, able to maintain sternal recumbency and walk but may be ataxic

2: drowsy, able to maintain sternal recumbency but unable to stand

3: fast asleep, unable to raise head

Sedation Score